1-

5-

A Report of Actinomycetoma from Southeastern Iran

M. Ghamgosha¹, K. Hassanpour², Zakaria Bameri³, M. Mellat⁴, Gh. Farnoosh⁵*

Department of Microbiology, Jahrom Branch, Islamic Azad University, Jahrom, Iran ²⁻ Sabzevar University of Medical Sciences, Sabzevar, Iran

- ³⁻ Tropical Medical Research Center, Zahedan University of Medical Sciences, Iran
- ⁴⁻ Nanobiotechnology Research Center, Baqiyatallah University of Medical Sciences, Tehran, Iran

Applied Biotechnology Research Center, Baqiyatallah University of Medical Sciences, Tehran, Iran E-mail: <u>rzfarnoosh@yahoo.com</u>

Abstract: Mycetoma is a chronic granulomatous infection present worldwide, and endemic in tropical and subtropical regions. The infection is caused by the traumatic inoculation of a fungus (eumycetoma) or a bacterium (actinomycetoma). Although several cases have been reported in Iran, this case was the first report in Sistan and Baluchestan Province – southeastern area in Iran. In this report, a 41-year-old man with a history of trauma in his foot followed by diving in a pond around Zahedan, Iran has been presented. Nodular sinus lesions containing pus and granular grains were observed. Actinomycetoma was confirmed by direct examination, culture and biochemical tests. All tests showed the causative agent of mycetoma as Actinomadura Madura.

[M. Ghamgosha, K. Hassanpour, Zakaria Bameri, M. Mellat, Gh. Farnoosh. A Report of Actinomycetoma from Southeastern Iran. *Life Sci J* 2013;10(9s):374-376] (ISSN:1097-8135). <u>http://www.lifesciencesite.com</u>. 52

Keywords: Mycetoma; Tropical Infections; Actinomycetoma.

Introduction

Mycetoma is a chronic granulomatous infection affecting the skin, subcutaneous tissues and bone. This infection is considered as endemic in certain foci in tropical and subtropical areas (1). The infection is caused by the traumatic inoculation of a fungus (eumycetoma) or a bacterium (actinomycetoma) (2). Mycetoma caused by bacteria can normally be managed effectively with antibacterial medication alone, while infections with fungi require antifungal medication and surgery (2).

Clinically, it is characterized by a firm swelling with abscesses and fistulae discharging pus that contains granules or grains of the causal agent. Their color, size, consistency and histopathology contribute to their identification. Cultures and metabolic studies determine the disease's etiology (3). The most common site of occurrence is foot (approximately 70% of cases), which explains the synonym *Madura foot* (4). Infection is caused by true fungi in 40% of cases, and by filamentous bacteria in 60% of cases (5).

The Case

A 41-year-old man with a history of trauma in his foot followed by diving in a pond around Zahedan (Pabyd village), Iran referred to Nabi-e-Akram Hospital. Interconnected nodular sinus lesions containing pus and granular grains were observed by clinical examination (Figure 1). The diagnosis of Actinomycetoma was confirmed by aspiration of the pus and granule from abscess and direct examination, culture as well as biochemical tests (Figures 1-4). The smear was negative with Ziehl-Neelson (Acid fast staining) and PAS staining, but positive with gram and Gimenez staining and gram positive filamentous bacteria was observed. After growth in BHI broth (Brain heart infusion broth) and Chocolate agar, the biochemical tests were done, the results of which are followed in Table 1. All tests showed that the causative agent of mycetoma was Actinomadura Mad

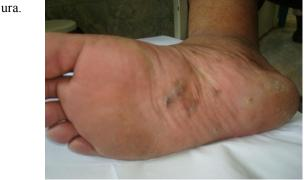

Figure 1: Nodular sinus lesions containing pus and granular grains

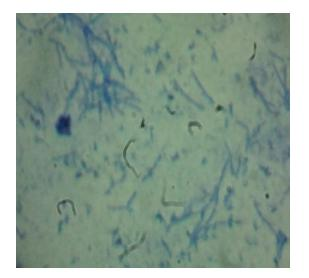

Figure 2: Gimenez staining, filamentous bacteria are observed in direct smear.



Figure 3: Growth of Actinomycetoma on BHI broth medium

Table 1. Results of bioenennear tests	
Tests	Results
Gelatin hydrolysis	Positive
Casein hydrolysis	Positive
Urease	Negative
Xanthine hydrolyze	Negative
Tyrosine hydrolyze	Positive

Table 1: Results of biochemical tests

Discussion

Mycetoma is endemic in the tropics and subtropics, namely Africa, Mexico and India; it is named after the region of India where it was first described in 1842. However, it can also be found in natives of areas of Central and South America and the Middle or Far East between latitudes of 15°S and 30° N. The incidence of mycetoma is likely to rise in temperate regions as well, due to increases in worldwide travel. It commonly presents between 20 to 50 years of age, with a male to female ratio of 2.2:1 (5).

The two main etiological groups of mycetoma - actinomycetic mycetoma and eumycetic mycetoma are caused by a number of species. Over 30 species have been identified to cause mycetoma. Actinomycetoma is caused by a group of filamentous bacteria (6).

Distinction between eumycetoma and actinomycetoma is very important for the treatment (7). Grains from eumycetomas are large in comparison to actinomycetomas with an average measurement of 0.5-2.0 mm and 20-100 µm, respectively. Eumycetomas can produce both black and white colored grains that can be visualized without a microscope; most grains from actinomycetomas are white to yellow in color and are not easily seen with the naked eye (1). A Gram stain is of considerable value in distinguishing between actinomycetoma and eumycetoma; the fine, branching filaments, only about 1 micron thick, within the grains of actinomycetoma are grampositive, whereas the grains of eumycetoma are gram negative (8).

It is essential to start the treatment at an early stage (9). Mycetoma caused by bacteria can usually be managed effectively with antibacterial medication alone, while infections with fungi require antifungal medication and surgery. Without proper treatment, mycetoma can lead to deformity, amputation, and death.

Conclusion

Although several cases were reported in Iran (10), this case is the first report in Sistan and Baluchistan province, Iran. In this area, foot is the most common site of affection (73.8%) (11), and in the present study, foot was infected. In other areas in Iran, the most common agents causing Actinomycetoma are Actinomadura Madura (23%). The present study showed that Actinomadura Madura caused of Mycetoma.

Corresponding author

Gholamreza Farnoosh, Department of Microbiology, Jahrom Branch, Islamic Azad University, Jahrom, Iran E-mail: rzfarnoosh@yahoo.com

Tel: +98 21 88600046 Fax: +98 21 82482549

References

- 1- Austin Liu, Jennifer L, Maender, Neil Coleman, Sylvia Hsu, Ted Rosen. Actinomycetoma with negative culture: a therapeutic challenge. Dermatology Online Journal. 14(4):5. [PubMed].
- 2- Lichon V, Khachemoune A. Mycetoma: a review. Am J Clin Dermatol. 2006; 7(5):315-21.
- 3- Welsh O, Salinas MC, Rodríguez MA. Treatment of eumycetoma and actinomycetoma. Curr Top Med Mycol. 1995;6:47-71.
- 4- Fahal AH. Mycetoma: A thorn in the flesh. Trans R Soc Trop Med Hyg 2004; 98:3-11.
- 5- Magana M. Mycetoma. Int J Dermatol 1984; 23:221-36.
- 6- Negroni R, Lopez Daneri G, Arechavala A, Bianchi MH, Robles AM. Clinical and microbiological study of mycetomas at the

8/12/2013

Muniz Hospital of Buenos Aires between 1989 and 2004. Rev Argent Microbiol 2006; 38:13-8.

- Dieng MT, Sy MH, Diop BM, Niang SO, Ndiaye
 B. Mycetoma: 130 cases. Ann Dermatol Venereol 2003 130(1 Pt 1): 16-9.
- 8- Pilsczek FH, Augenbraun M. Mycetoma fungal infection: Multiple organisms as colonizers or pathogens. Rev Soc Bras Med Trop 2004; 40:463-5.
- 9- Kumar, MJ, Gowda N. Maduramycosis of the Foot: A case report of Boyd's Amputation as a salvage procedure in late presentation. FAOJ 2011; 4 (3): 2.
- 10- Samsadini S, Samsi meimandi S, Sadre eshkavari S and Vahireza S. Report of two cases of Mycetoma in Islamic Republic of Iran. Eastern Mediterranean Health Journal 2007; 13(5): 1219-22.